

SYNERGY™

RUDY 8 Year Old Scottish Terrier



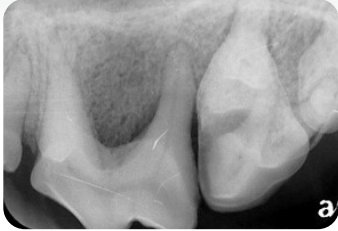

PRE-OP



IMMEDIATE POST -OP



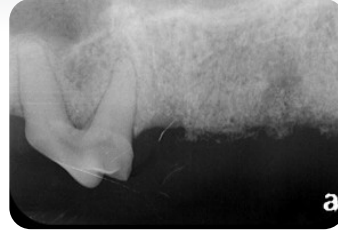

1 MONTH FOLLOW UP

100% SYNERGY

DX & PROCEDURE:

Ulcerative Parodontal Stomatitis. Note deep pocket at distal root of 4th premolar, requiring extraction of premolar and molars. Extraction sites filled with 100% VTS SYNERGY.

OBSERVATION:

Bone of excellent quality, no vertical bone loss, maintenance of interproximal bone.

BONGO 2 Year Old Siamese



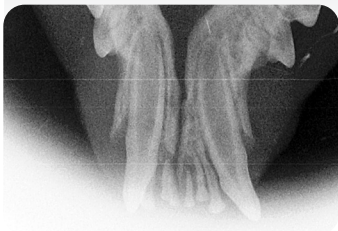

PRE-OP



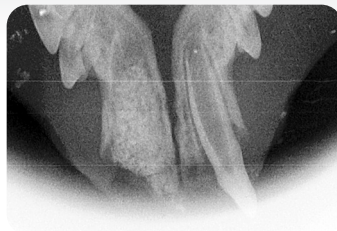

IMMEDIATE POST -OP



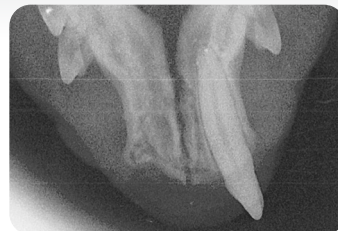

1 YEAR FOLLOW UP

100% SYNERGY

DX & PROCEDURE:

Feline stomatitis involving right mandibular canine and incisors. Extraction site filled with 100% SYNERGY.

OBSERVATION:

Good bone fill, minimal bone loss. Good mandibular stability.

INDIA 6 Year Old Shar-Pei



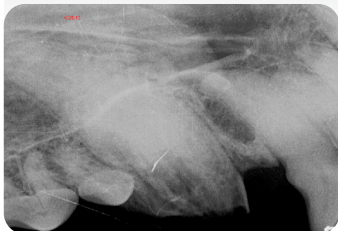

PRE-OP



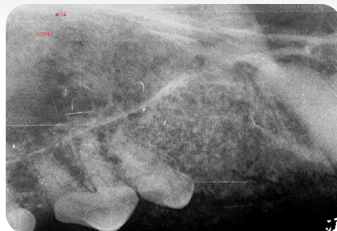

IMMEDIATE POST -OP



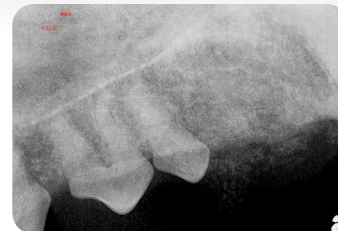

3 MONTH FOLLOW UP

25:75 SYNERGY + XENOGRAFT

DX & PROCEDURE:

Canines fractured secondary to internal root resorption; (patient affected by Sharpei fever). Canines extracted and sites filled with VTS SYNERGY and xenograft (VTS Orthomix equine), 25:75 mixture, covered with VTS OSSIFLEX Membrane.

OBSERVATION:

Good bone response. Evidence of remodeling seen at 3 months.



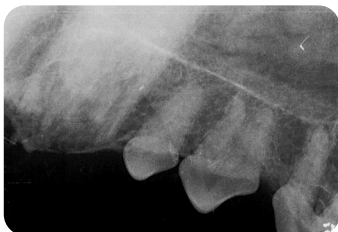

PRE-OP



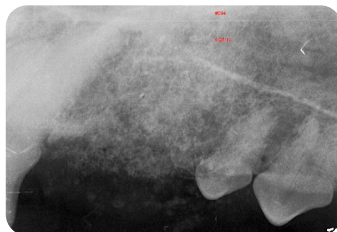

IMMEDIATE POST -OP



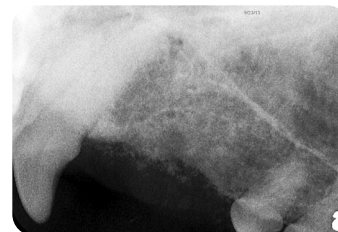

3 MONTH FOLLOW UP

SYNERGY™

ROXY 12 Year Old Greyhound



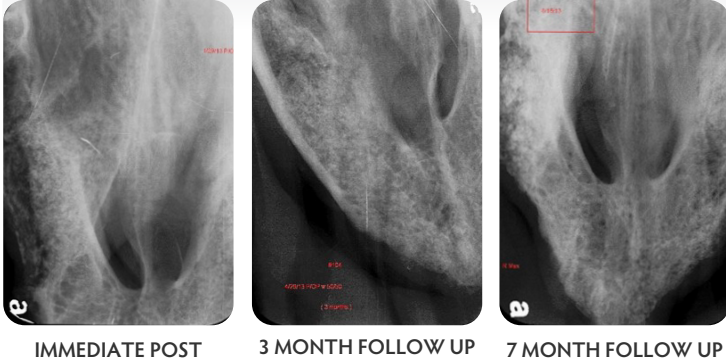

50:50 SYNERGY + XENOGRAFT

DX & PROCEDURE:

Severe, advanced periodontal disease requiring full mouth extraction. Extraction sites filled with VTS SYNERGY and xenograft (VTS Orthomix equine), 50:50 mixture.

OBSERVATION:

At 3 months, VTS SYNERGY/xenograft mixture has healed in well. Follow up at 7 months shows continued remodeling and maintenance of bone height. Dense cortical bone evident on superior margin of mandible.



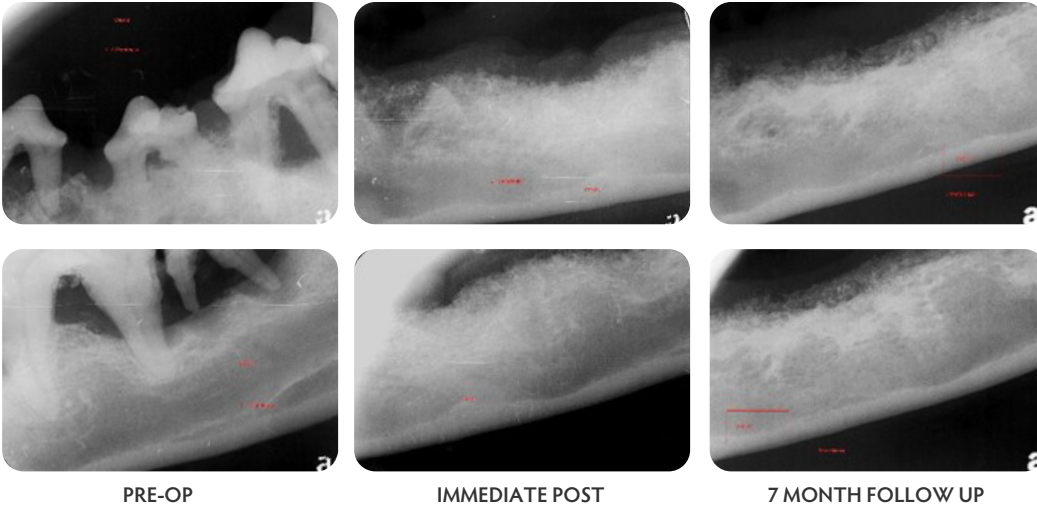

CARLOS 2.5 Year Old Boxer



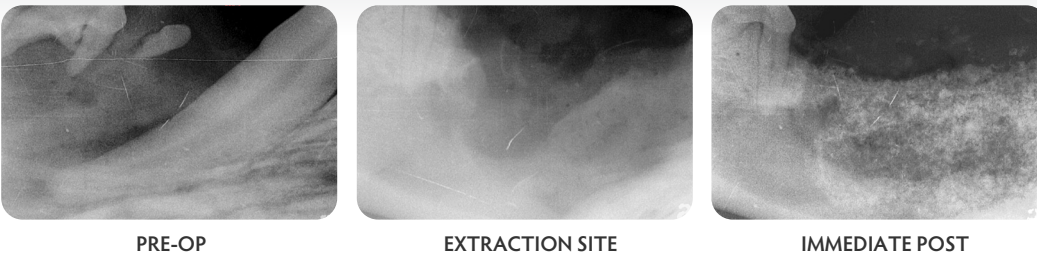

100% SYNERGY + DEMIN BLOCK

DX & PROCEDURE:

Dentigerous cyst. Extraction sites filled with VTS PRESSFIT Block and VTS SYNERGY.

OBSERVATION:

The outline of the PRESSFIT block is visible, surrounded by VTS SYNERGY in the immediate post-op image. At 3 mos there is excellent bone remodeling. VTS PRESSFIT block re-mineralizing nicely.

